DRAMIŃSKI®
ELECTRONICS IN AGRICULTURE

Imágenes reproductivas en vacas utilizando la sonda rectal de corte transversal - 180º

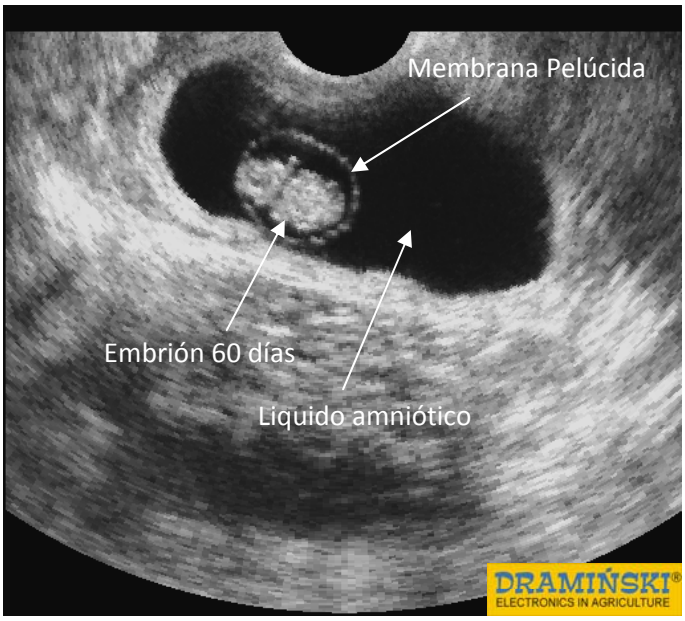

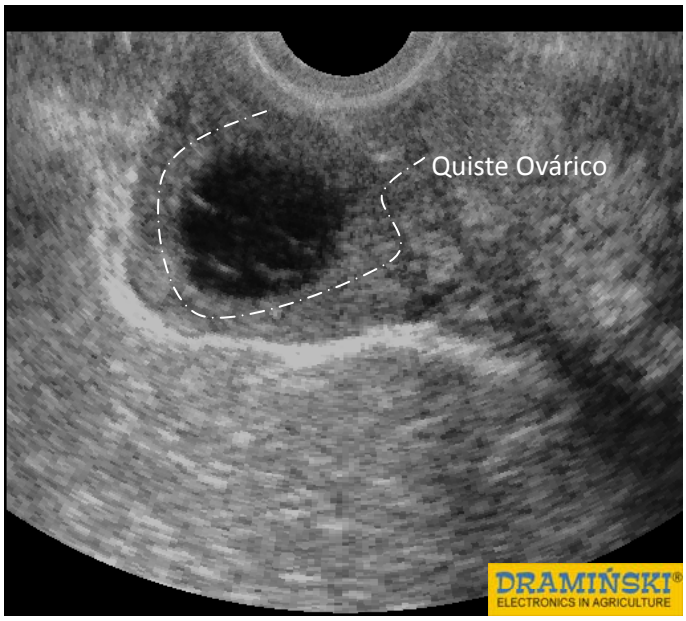

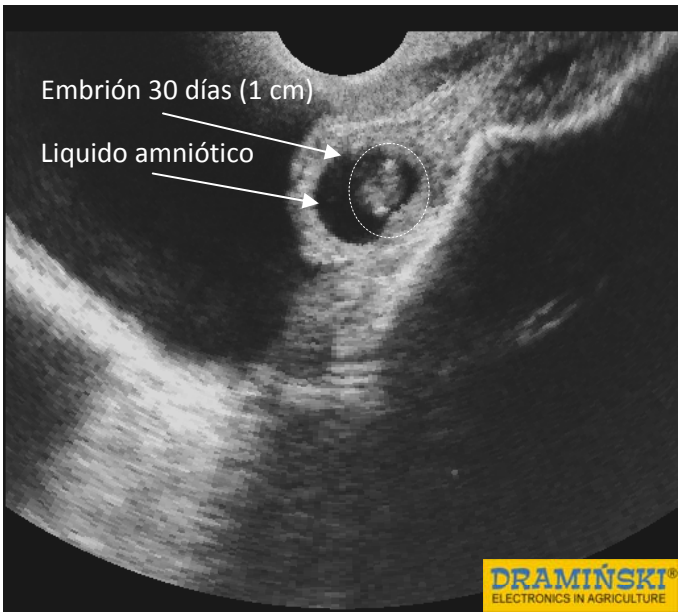

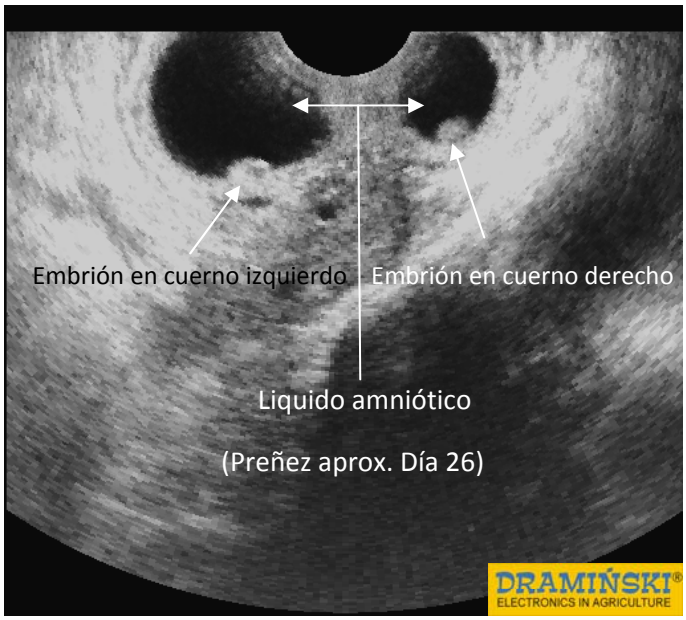

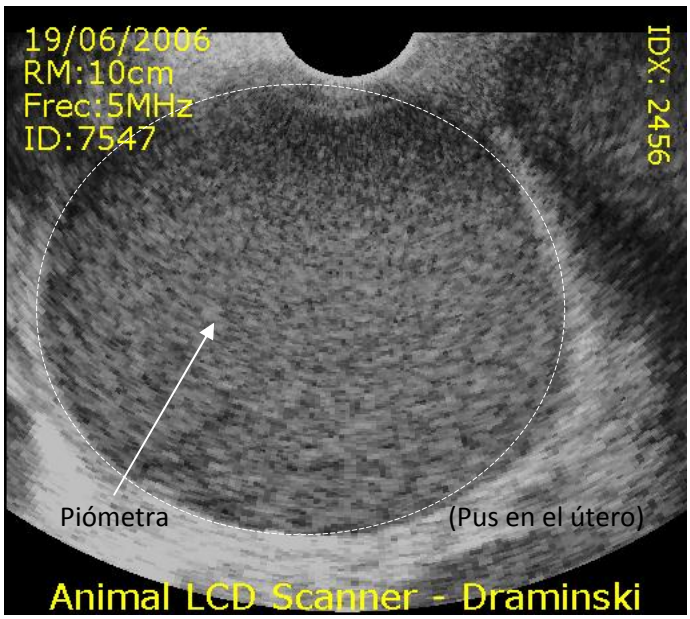

DRAMINSKI AMERICA LATINA® - Group INTERFARMTECH®
Rambla Rep. de Mexico 5721 Of. 103 – Montevideo, Uruguay
Tel/Fax: + 598-2-600 4559
americalatina@draminski.com – www.americalatina.draminski.com